

2020

Aortic Arch Thrombus and Pulmonary Embolism in a COVID-19 Patient

P. Gandotra

Zucker School of Medicine at Hofstra/Northwell, pgandotra@northwell.edu

A. Supariwala

Zucker School of Medicine at Hofstra/Northwell, asupariwala@northwell.edu

S. Selim

Northwell Health, sselim@northwell.edu

G. Garra

Zucker School of Medicine at Hofstra/Northwell, ggarra@northwell.edu

L. Gruberg

Zucker School of Medicine at Hofstra/Northwell, lgruberg@northwell.edu

Follow this and additional works at: <https://academicworks.medicine.hofstra.edu/articles>



Part of the [Cardiology Commons](#)

Recommended Citation

Gandotra P, Supariwala A, Selim S, Garra G, Gruberg L. Aortic Arch Thrombus and Pulmonary Embolism in a COVID-19 Patient. . 2020 Jan 01; ():Article 6600 [p.]. Available from: <https://academicworks.medicine.hofstra.edu/articles/6600>. Free full text article.

This Article is brought to you for free and open access by Donald and Barbara Zucker School of Medicine Academic Works. It has been accepted for inclusion in Journal Articles by an authorized administrator of Donald and Barbara Zucker School of Medicine Academic Works. For more information, please contact academicworks@hofstra.edu.



Since January 2020 Elsevier has created a COVID-19 resource centre with free information in English and Mandarin on the novel coronavirus COVID-19. The COVID-19 resource centre is hosted on Elsevier Connect, the company's public news and information website.

Elsevier hereby grants permission to make all its COVID-19-related research that is available on the COVID-19 resource centre - including this research content - immediately available in PubMed Central and other publicly funded repositories, such as the WHO COVID database with rights for unrestricted research re-use and analyses in any form or by any means with acknowledgement of the original source. These permissions are granted for free by Elsevier for as long as the COVID-19 resource centre remains active.



<https://doi.org/10.1016/j.jemermed.2020.08.009>

Clinical Communications: Adult

AORTIC ARCH THROMBUS AND PULMONARY EMBOLISM IN A COVID-19 PATIENT

Puneet Gandotra, MD, Azhar Supariwala, MD, Samy Selim, MD, Gregory Garra, DO, and Luis Gruberg, MD

Southside Hospital at Northwell Health, Bay Shore, New York and Donald and Barbara Zucker School of Medicine at Hofstra/Northwell, Hempstead, New York

Reprint Address: Gregory Garra, DO, Emergency Medicine, Southside Hospital, 301 East Main Street, Bay Shore, NY 11706

Abstract—Background: Coronavirus disease 2019 (COVID-19) is associated with endothelial inflammation and a hypercoagulable state resulting in both venous and arterial thromboembolic complications. We present a case of COVID-19-associated aortic thrombus in an otherwise healthy patient. **Case Report:** A 53-year-old woman with no past medical history presented with a 10-day history of dyspnea, fever, and cough. Her pulse oximetry on room air was 84%. She tested positive for severe acute respiratory syndrome coronavirus 2 infection, and chest radiography revealed moderate patchy bilateral airspace opacities. Serology markers for cytokine storm were significantly elevated, with a serum D-dimer level of 8180 ng/mL (normal < 230 ng/mL). Computed tomography of the chest with i.v. contrast was positive for bilateral ground-glass opacities, scattered filling defects within the bilateral segmental and subsegmental pulmonary arteries, and a large thrombus was present at the aortic arch. The patient was admitted to the intensive care unit and successfully treated with unfractionated heparin, alteplase 50 mg, and argatroban 2 µg/kg/min. **Why Should an Emergency Physician Be Aware of This?:** Mural aortic thrombus is a rare but serious cause of distal embolism and is typically discovered during an evaluation of cryptogenic arterial embolization to the viscera or extremities. Patients with suspected hypercoagulable states, such as that encountered with COVID-19, should be screened for thromboembolism, and when identified, aggressively anticoagulated. © 2020 Elsevier Inc. All rights reserved.

Keywords—COVID-19; aortic thrombus; arterial thromboembolism; hypercoagulable state

INTRODUCTION

The coronavirus disease 2019 (COVID-19) pandemic has affected more than 20 million humans globally and caused over 164,000 deaths in the United States alone. Up to 20% of all COVID-19 patients require hospitalization, and 10% may develop severe symptoms that will require admission to an intensive care unit and mechanical ventilation (1). From initial reports, it has become clear that a large percentage of these critically ill patients develop a prothrombotic state that has been attributed to a variety of factors, including antiphospholipid antibodies and vascular endothelial inflammation (endotheliitis) (2,3). We report the case of a patient who presented to our institution with severe acute respiratory syndrome due to COVID-19, complicated by a large-vessel thrombosis.

CASE REPORT

An otherwise healthy 53-year-old woman presented with dyspnea, fever, and cough that had started approximately 10 days prior to her hospitalization. The patient tested positive for severe acute respiratory syndrome coronavirus 2 (SARS-CoV-2) infection. In the Emergency Department she was noted to be afebrile but hypoxic. Oxygen saturation was 84% on room air, improving to 88% with a nasal cannula and to 98% with a nonrebreather mask. Initial blood tests showed a serum D-dimer level

of 8180 ng/mL (normal < 230 ng/mL), activated partial thromboplastin time 33.5 s (normal 27.5–35.5 s), prothrombin time 12.2 s (normal 10.6–13.6 s), international normalized ratio 1.08 (normal 0.88–1.16 ratio), and platelet count $281 \times 10^9/L$ (normal 150–400 K/uL). Serum ferritin level peaked at 1058 ng/mL (normal, 15–150 ng/mL) and C-reactive protein at 10.04 mg/dL (normal < 0.4 mg/dL). Chest x-ray study revealed moderate patchy bilateral airspace opacities, worse in the mid to lower lungs. Computed tomography examination of the chest revealed severe bilateral ground-glass opacities in the lungs with some subpleural sparing and a more consolidative appearance at the bilateral lower lobes (Figures 1A and 1B). There was no pleural effusion. There were scattered filling defects within the bilateral segmental and subsegmental pulmonary arteries, with a mild to moderate clot burden. The heart was within normal limits in size, with no evidence of right heart strain. A large thrombus was present at the aortic arch (Figures 2A and 2B). The ascending and descending aorta were not enlarged, with no evidence of atherosclerosis or vessel wall abnormality. The aortic arch had atherosclerotic plaque at the site of thrombus without evidence of penetrating ulcer. There were no signs of central nervous system, hepatic, renal, splenic, or peripheral embolization. A thrombus was also seen in the suprahepatic inferior vena cava (Figure 2C). Venous duplex of the lower extremities did not reveal any evidence of deep venous thrombosis. The patient was treated with hydroxychloroquine 400 mg/day, azithromycin 250 mg/day, unfractionated heparin, alteplase 50 mg, and argatroban 2 $\mu\text{g}/\text{kg}/\text{min}$, with partial resolution of the thrombus on follow-up computed tomography and no in-hospital adverse events.

DISCUSSION

COVID-19 has a broad range of clinical manifestations. Although initially described as a respiratory disease

resulting in severe and progressive respiratory failure, a disproportionate number of patients have developed cardiovascular involvement across different organs and multiple vascular beds. Case reports and observational cohort studies support both a hypercoagulable state and a thrombo-inflammatory response associated with SARS-CoV-2 infection. Blood coagulation derangements including elevated D-dimer, fibrinogen, and fibrin degradation products, as well as low antithrombin levels compared with a healthy control population, are documented (4). D-dimer elevations more than 1000 ng/mL have been associated with increased COVID-19 mortality (5). Although there are no set cut-off values for the work-up of active thromboembolic disease in patients with COVID-19, a single-center retrospective study suggested that a D-dimer cutoff of > 3000 ng/mL predicted venous thromboembolism with a sensitivity, specificity, and negative predictive value of 76.9%, 94.9%, and 92.5%, respectively (6).

The incidence of venous thromboembolism during COVID-19 infection is reported as high as 25%, and arterial vascular events in up to 4% (7,8). Kashi et al. reported seven cases of severe arterial thrombosis, including two COVID-19 patients with asymptomatic floating thoracic aortic thrombi (9). Hypercoagulable states are commonly identified in patients with aortic mural thrombus (10).

There are numerous therapeutic options for the management of aortic mural thrombus. However, no definitive consensus on treatment of aortic thrombus exists. Fayad et al. found that patients receiving anticoagulation, either as the primary treatment modality or after aortic surgery, were less likely to experience recurrent peripheral embolic events (odds ratio 0.3; 95% confidence interval 0.1–1) (10). An anticoagulation first approach is recommended in the setting of mild distal organ involvement (11).

Pharmacological thrombosis prophylaxis and treatment in all COVID-19 patients have been empiric and vary across institutions. Until further data are available,

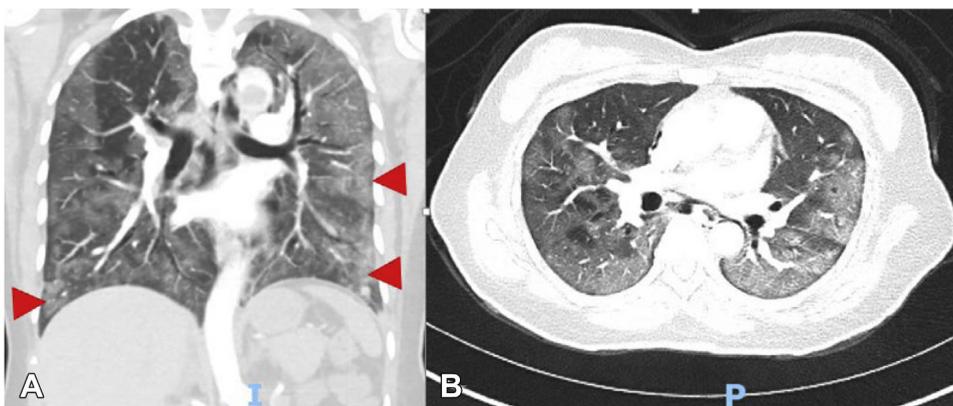

Figure 1. Chest computed tomography with (A) sagittal and (B) coronal views showing ground-glass opacities (arrows).

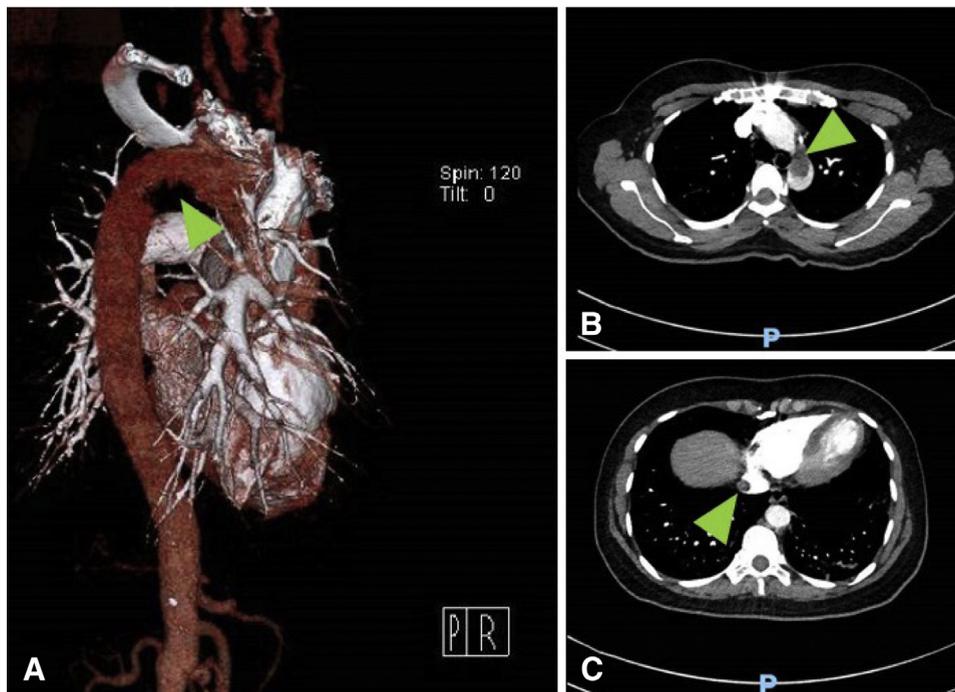

Figure 2. (A) Computed tomography (CT) with three-dimensional reconstruction of the aortic arch with a filling defect (arrow). (B) Coronal view of the chest, with a large thrombus present in the aortic arch (arrow). (C) CT of the chest with a thrombus seen in the suprahepatic portion of the inferior vena cava (arrow).

COVID-19 patients with embolic complications should be screened and aggressively treated for possible large-vessel thrombosis.

WHY SHOULD AN EMERGENCY PHYSICIAN BE AWARE OF THIS?

Mural aortic thrombus is a rare but serious cause of distal embolism, and is typically discovered during an evaluation of cryptogenic arterial embolization to the viscera or extremities. Patients with suspected hypercoagulable states, such as that encountered with COVID-19, should be aggressively anticoagulated and referred to endovascular services.

REFERENCES

1. Guan WJ, Ni ZY, Hu Y, et al. Clinical characteristics of coronavirus disease 2019 in China. *N Engl J Med* 2020;382:1708–20.
2. Zhang Y, Xiao M, Zhang S, et al. Coagulopathy and antiphospholipid antibodies in patients with COVID-19. *N Engl J Med* 2020;382:e38.
3. Varga Z, Flammer AJ, Steiger P, et al. Endothelial cell infection and endotheliitis in COVID-19. *Lancet* 2020;395:1417–8.
4. Han H, Yang L, Liu R, et al. Prominent changes in blood coagulation of patients with SARS-CoV-2 infection. *Clin Chem Lab Med* 2020;58:1116–20.
5. Zhou F, Yu T, Du R, et al. Clinical course and risk factors for mortality of adult inpatients with COVID-19 in Wuhan, China: a retrospective cohort study. *Lancet* 2020;395:1054–62.
6. Cui S, Chen S, Li X, et al. Prevalence of venous thromboembolism in patients with severe novel coronavirus pneumonia. *J Thromb Haemost* 2020;18:1421–4.
7. Bompard F, Monnier H, Saab I, et al. Pulmonary embolism in patients with COVID-19 pneumonia. *Eur Respir J* 2020;56:2001365.
8. Klok FA, Kruip MJ, van der Meer NJ, et al. Incidence of thrombotic complications in critically ill ICU patients with COVID-19. *Thromb Res* 2020;191:145–7.
9. Kashi M, Jacquin A, Dakhil B, et al. Severe arterial thrombosis associated with COVID-19 infection. *Thromb Res* 2020;192:75–7.
10. Fayad ZY, Semaan E, Fahoun B, et al. Aortic mural thrombus in the normal or minimally atherosclerotic aorta. *Ann Vasc Surg* 2013;27:282–90.
11. Reyes Valdivia A, Duque Santos A, Garnica Ureña M, et al. Anticoagulation alone for aortic segment treatment in symptomatic primary aortic mural thrombus patients. *Ann Vasc Surg* 2017;43:121–6.